

## Alcohol sclerotherapy of human immunodeficiency virus related parotid lymphoepithelial cysts

E MEYER, D E LUBBE, J J FAGAN

### Abstract

**Objective:** The aim of the study was to determine the effectiveness of alcohol sclerotherapy in patients with human immunodeficiency virus related salivary gland disease.

**Study design:** Prospective study investigating the effectiveness of alcohol as a sclerosing agent.

**Setting:** Tertiary referral hospital.

**Patients:** Eleven human immunodeficiency virus positive patients with benign lymphoepithelial cysts were included in the study, from July 2005 to September 2006.

**Interventions:** Alcohol sclerotherapy was performed under local anaesthesia, with alcohol infiltrated into the benign lymphoepithelial cysts.

**Results:** Alcohol injection sclerotherapy proved to be an effective, simple, cheap, ambulatory procedure for patients who did not qualify for antiretroviral treatment.

**Key words:** HIV; AIDS; Parotid; Salivary Glands; Sclerotherapy; Alcohol

### Introduction

Globally, it is estimated that over 36 million people are infected with the human immunodeficiency virus (HIV). It is estimated that there are 27 million HIV positive people in Sub-Saharan Africa, 5.5 million of whom reside in South Africa.

The natural history of HIV infection without antiretroviral treatment is characterised by three phases. The initial acute phase lasts up to 12 weeks, and is followed by a chronic or latent phase, which may last over a decade without treatment; this is followed, finally, by the acquired immunodeficiency syndrome (AIDS) phase, marked by AIDS-defining illnesses and a reduced cluster of differentiation four glycoprotein (CD4) T cell count of  $<200$  cells/mm<sup>3</sup>. Because of concerns regarding side effects of highly active antiretroviral therapy and viral resistance, treatment is generally only commenced when the CD4 count drops to below 200 cells/mm<sup>3</sup>.

Human immunodeficiency virus/AIDS is now probably the most common parotid pathology in Sub-Saharan Africa. In a Brazilian study, the parotid glands of 100 patients who had died of AIDS were histologically examined. None of the patients had suffered antemortem salivary symptoms. Fifty-one per cent of the parotid glands revealed significant histological changes: 29 had non-specific chronic sialadenitis; 22 had infectious pathologies including mycobacterioses, cytomegalovirus,

cryptococcus and histoplasmosis; six had lymphoepithelial cysts; one had non-Hodgkin's lymphoma; and there was one case of Warthin's tumour.<sup>1</sup> Despite the lack of a non-AIDS control group, this study does suggest that salivary pathology is very common in patients with HIV.

Human immunodeficiency virus related benign lymphoepithelial cysts are typically bilateral (in up to 80 per cent of patients) and multiple (in up to 90 per cent).<sup>2</sup> They generally present in the chronic or latent phase of HIV infection, when the CD4 count is between 300 and 600 cells/mm<sup>3</sup>. They occur in up to 10 per cent of children with HIV, and may be the first indication of HIV infection.<sup>2</sup>

The differential diagnosis of parotid cysts includes: branchial cysts; salivary duct cysts; traumatic sialocoeles; Sjögren's syndrome; lymphangiomas; cryptococcus; polycystic parotid disease; cystic tumours such as Warthin's, mucoepidermoid carcinoma and cystadenocarcinoma; cystic metastases from cutaneous squamous cell carcinoma and melanoma; hydatid cysts; tuberculous abscesses; and even possible confusion with a lipoma.

The key diagnostic points for HIV-related benign lymphoepithelial cysts are listed in Table I.

The pathophysiology of HIV-related lymphoepithelial cysts is unresolved. It has been suggested that cysts may arise from epithelial ductular inclusions in lymph nodes.<sup>3</sup> It has also been proposed that,

From the Division of Otolaryngology, University of Cape Town Faculty of Health Sciences, South Africa.

Presented at the Second International Congress on Salivary Gland Diseases, 19–21 October 2007, Pittsburgh, Pennsylvania, USA.

Accepted for publication: 14 May 2008. First published online 1 July 2008.

TABLE I  
KEY DIAGNOSTIC POINTS FOR HIV-RELATED BENIGN LYMPHOEPITHELIAL CYSTS

HIV positive	
Chronic or latent phase of HIV disease	
Cysts commonly bilateral & multiple	
Cervical adenopathy	
FNAC: clear, proteinaceous fluid, epithelial & lymphoid cells	
Imaging (generally not required):	
– Multiloculated, large, bilateral, thin-walled parotid or periparotid cysts	
– Dense nodular infiltrate in & around parotid gland	
– Cervical adenopathy	
HIV = human immunodeficiency virus; FNAC = fine needle aspiration cytology	

because of the favourable response to antiretrovirals, HIV-induced cytokines and lymphoid hyperplasia may stimulate ductal epithelium to produce secretions, which form cysts without communicating ducts.<sup>3</sup>

As regards clinical course, lymphoepithelial cysts increase in size, become disfiguring and mark the patients as being HIV positive. However, they do respond well to antiretrovirals, and do not appear to predispose to lymphoma.<sup>2</sup>

The management of HIV-related benign lymphoepithelial cysts is as follows. Patients with CD4 counts below 200 cells/mm<sup>3</sup> qualify for antiretroviral therapy, and the cysts usually resolve with this treatment, without further intervention.<sup>2</sup> Patients in the chronic or latent phases of HIV, with CD4 counts above 200 cells/mm<sup>3</sup>, present a management dilemma. They may be managed by simple observation, and some might receive antiretrovirals for other reasons. Simple, repeated aspiration is unhelpful. The multicentric nature of the disease makes it difficult to access and drain all the cysts. Low-dose radiation therapy has had some temporary success;<sup>4</sup> however, with HIV now a chronic, long-term illness, such treatment raises ethical concerns about radiation-induced malignancy, and may compromise radiation therapy for subsequent AIDS-related malignancy. Radiation therapy also has the potential to cause painful xerostomia.<sup>4,5</sup> Parotidectomy exposes

medical staff to HIV for the sake of what is essentially a cosmetic problem.

Sclerotherapy has met with some success.<sup>5</sup> However, the sclerosants used thus far have generally been unavailable in developing world countries, and injectable tetracycline has been discontinued. Therefore, we undertook a study of alcohol injection sclerotherapy.

Doxycycline has been proven as a successful sclerosing agent, both in children and adults. It has a low pH and is thought to induce an inflammatory response with secondary adhesion and obliteration of the cyst.<sup>5,6</sup> However, this drug is no longer available in South Africa.

Another agent that has recently been used is sodium morrhuate, a detergent sclerosant which works by a mechanism of protein theft denaturation. The only reported complications with this agent were post-operative oedema and tenderness over the injected sight. However, all patients thus treated were taken to the operating theatre to perform the procedure. There was an average 91.5 per cent reduction in cyst size.<sup>7</sup>

Pure ethanol has been used in the past as a sclerosing agent for renal, thyroid and hepatic cysts, with good success and no significant complications.<sup>8-10</sup> It is extremely cheap, which makes it an ideal choice for use in the developing world.

**Material and method**

Human immunodeficiency virus positive, adult patients seen at Groote Schuur Hospital between July 2005 and September 2006 with a clinical diagnosis of benign lymphoepithelial cysts of the parotid glands were included in the study. Patients' CD4 counts were determined, and patient consent was obtained as per the study protocol, which was approved by the University of Cape Town ethics committee.

The equipment used for sclerotherapy was simple, and included local anaesthetic, a butterfly needle, a vial of 95 per cent alcohol (which costs only 10 American cents (99 South African cents)). The procedures were performed in the ENT out-patient department.

After infiltrating the skin with local anaesthetic, the butterfly needle was inserted into the cyst and

TABLE II  
PATIENT DATA

Age (yrs)	Bilateral cysts?	HIV status known?	CD4 count (cells/mm <sup>3</sup> )	Cyst area (mm <sup>2</sup> )			
				R cyst	2nd R cyst	L cyst	2nd L cyst
43	Yes	Yes	101	310	>1 cysts	760	>1 cysts
34	No	Yes	132			1431	
45	No	No	428			400	
26	No	Yes	274	3500			
32	No	Yes	523			1500	
32	No	No	Unknown	2500			
38	Yes	Yes	86	1500	1600	>1 cysts	
25	No	Yes	401				
48	Yes	Yes	200	812		1517	
38	No	No	Unknown	300			
33	No	Yes	338	1500			

Yrs = years; HIV = human immunodeficiency virus; CD4 = cluster of differentiation four glycoprotein T cell; R = right; L = left

TABLE III  
FOLLOW-UP STATISTICS

Pt no	Pt happy?		FU time (mths)
	1st FU	2nd FU	
1	Yes		2
2	Yes		1
3	Yes	Yes	14
4	Yes	Yes	5
5	No*	No†	5
6	Yes	Yes	5
7	Yes	Yes	5
8	Yes	Yes	5
9	Yes	Yes	12
10	Yes	Yes	3
11	Yes	Yes	12

\*10 ml aspirated; †nodes palpable, no cyst. Pt no = patient number; FU = follow up; mths = months

secured to the skin with tape. The cyst was aspirated to dryness. A volume of alcohol, equal to 25 per cent of the volume aspirated, was then injected into the cyst and re-aspirated after 10 minutes. All clinically apparent cysts were injected, until no cysts were palpable. The aspirate was only sent for cytological analysis if the referring institution had not already done so.



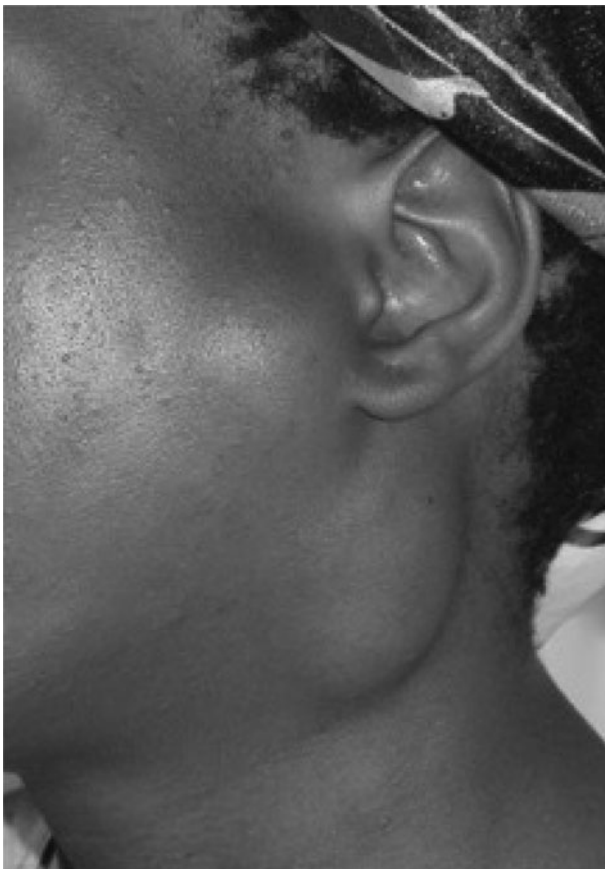

FIG. 1

Pre-sclerotherapy human immunodeficiency virus related salivary gland disease.



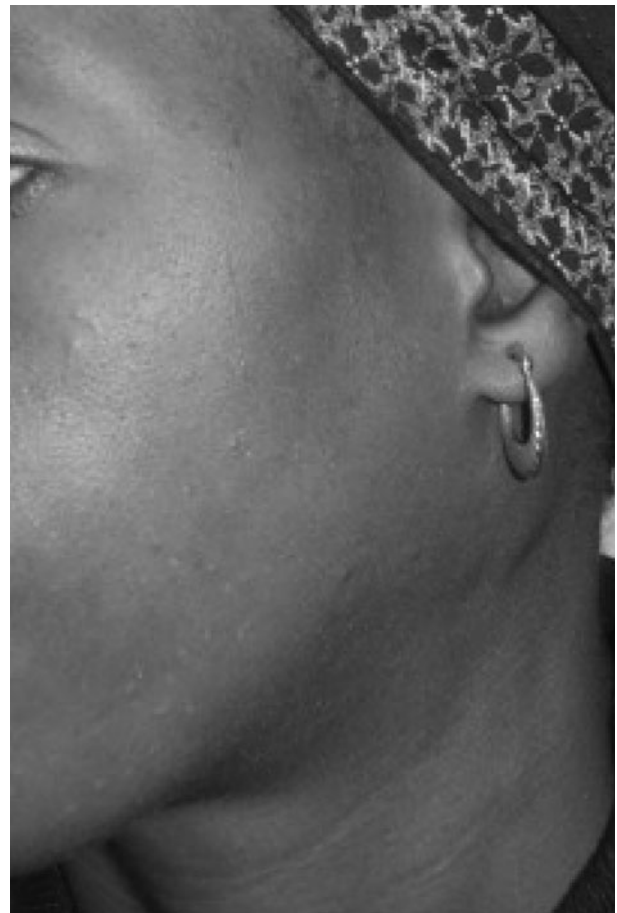

FIG. 2

Post-sclerotherapy result.

## Results

Eleven young adult patients were studied, 27 per cent of whom had not previously been aware of their HIV positive status (Table II). None were receiving antiretroviral medication. Nine patients had known CD4 counts, three of which were  $\leq 200$  cells/mm<sup>3</sup>. Cysts were bilateral in 27 per cent of patients. The cyst volumes initially aspirated varied between 3 and 35 mls. Injections were not painful, and there were no complications. The average follow-up time was 5.7 months (Table III). Three patients required a second injection sclerotherapy procedure. All but one patient were pleased with the cosmetic results (Table III).

## Discussion

Benign lymphoepithelial cysts can be very large and disfiguring for HIV patients, who often feel stigmatised by this visible manifestation of HIV infection. For patients who do not qualify for antiretroviral therapy, simple, repeated aspiration is unhelpful, low-dose radiation therapy raises ethical concerns, and parotidectomy is an invasive and time-consuming surgical procedure posing significant risk to the facial nerve.

Injection sclerotherapy has previously been reported, using a number of sclerosants such as a doxycycline and sodium morrhuate. Alcohol has

been successfully used for thyroid, hepatic and renal cysts. Alcohol is very cheap and readily available, and is therefore an ideal agent especially in the developing world. Different studies of sclerotherapy for non-parotid cysts have varied both the volume of alcohol injected and the time it is left in situ. We arbitrarily selected a volume of 25 per cent of the cyst aspirate and an in situ time of 10 minutes. If the skin at the injection site was infiltrated with local anaesthesia, the procedure was pain-free. When local anaesthesia was omitted, there was a mild burning sensation which lasted a few seconds. The procedure is therefore well suited to an ambulatory care setting.

- **Human immunodeficiency virus (HIV)/ acquired immunodeficiency syndrome is now probably the most common parotid pathology in Sub-Saharan Africa**
- **The pathophysiology of lymphoepithelial cysts in HIV positive patients is unresolved. It has been suggested that cysts may arise from epithelial ductular inclusions in lymph nodes**
- **Benign lymphoepithelial cysts can be very large and disfiguring, and patients often feel stigmatised by this visible manifestation of HIV infection**
- **Alcohol sclerotherapy is a simple, safe, cheap, effective, ambulatory treatment for HIV-related benign lymphoepithelial cysts, particularly for patients who do not qualify for, or have no access to, antiretroviral therapy**

Lustig *et al.* have reported that cysts injected with doxycycline may require re-injection, and that smaller cysts show a more favourable response. Larger cysts are replaced by a palpable, fibrotic mass.<sup>11</sup> This is in agreement with our clinical experience.

Ultrasound studies in cases of HIV-related salivary gland disease show the presence of multiple parotid cysts with solid components.<sup>2,12</sup> Some of our patients required re-injection. However, it was not possible to determine whether the cysts we 're-injected' were the originally injected cyst(s) or completely new cysts. It is therefore possible that outcomes could be improved if multiple cysts were identified before aspiration and injected under ultrasound guidance. However, in the developing world, and especially in HIV clinics, reliance must be placed on clinical, rather than ultrasonographic, evaluation.

### Conclusions

Alcohol sclerotherapy is a simple, safe, cheap, effective, ambulatory treatment for HIV-related benign

lymphoepithelial cysts, particularly in patients who do not qualify for, or have no access to, antiretroviral therapy.

### References

- 1 Vargas PA, Mauad T, Böhm GM, Saldiva PH, Almeida OP. Parotid gland involvement in advanced AIDS. *Oral Dis* 2003;**9**:55–61
- 2 Dave SP, Pernas FG, Roy S. The benign lymphoepithelial cyst and a classification system for lymphocytic parotid gland enlargement in the pediatric HIV population. *Laryngoscope* 2007;**117**:106–13
- 3 Soberman N, Leonidas JC, Berdon WE, Bonagura V, Haller JO, Posner M *et al.* Parotid enlargement in children seropositive for human immunodeficiency virus: imaging findings. *AJR Am J Roentgenol* 1991;**157**:553–6
- 4 Kooper DP, Leemans CR, Hulshof MC, Claessen FA, Snow GB. Management of benign lymphoepithelial lesions of the parotid gland in human immunodeficiency virus-positive patients. *Eur Arch Otorhinolaryngol* 1998;**255**:427–9
- 5 Suskind DL, Tavill MA, Handler SD. Doxycycline sclerotherapy of benign lymphoepithelial cysts of the parotid: a minimally invasive treatment. *Int J Pediatr Otorhinolaryngol* 2000;**52**:157–61
- 6 Lustig LR, Lee KC, Murr A, Kingston T. Doxycycline sclerosis of benign lymphoepithelial cysts in patients infected with HIV. *Laryngoscope* 1998;**108**:1199–205
- 7 Marcus A, Moore CE. Sodium morrhuate sclerotherapy for the treatment of benign lymphoepithelial cysts of the parotid gland in the HIV patient. *Laryngoscope* 2005;**115**:746–9
- 8 Mohsen T, Gomha MA. Treatment of symptomatic simple renal cysts by percutaneous aspiration and ethanol sclerotherapy. *BJU Int* 2005;**96**:1369–72
- 9 Yang CF, Liang HL, Pan HB, Lin YH, Mok KT, Lo GH *et al.* Single-session prolonged alcohol-retention sclerotherapy for large hepatic cysts. *AJR Am J Roentgenol* 2006;**187**:940–3
- 10 Valcavi R, Frasoldati A. Ultrasound-guided percutaneous ethanol injection therapy in thyroid cystic nodules. *Endocr Pract* 2004;**10**:269–75
- 11 Lustig LR, Lee KC, Murr A, Deschler D, Kingdom T. Doxycycline sclerosis of benign lymphoepithelial cysts in patient infected with HIV. *Laryngoscope* 1988;**108**:1199–205
- 12 Martinoli C, Pretolesi F, Del Bono V, Derchi LE, Mecca D, Chiamondia M. Benign lymphoepithelial parotid lesions in HIV-positive patients: spectrum of findings at gray-scale and Doppler sonography. *AJR Am J Roentgenol* 1995;**165**:975–9

Address for correspondence:

Dr D E Lubbe,  
Division of Otolaryngology,  
University of Cape Town Faculty of Health Sciences,  
H-53 OMB, Groote Schuur Hospital,  
Observatory, Cape Town 7925,  
South Africa.

Fax: +27 21 448 8865  
E-mail: delubbe@kingsley.co.za

---

Dr D E Lubbe takes responsibility for the integrity of the content of the paper.

Competing interests: None declared

---